## Case 23.1

A 28 year-old Thai man from Khonkean

**Chief complaint:** Generalized erythematous edematous plaques on the trunk, face, and extremities for 2 weeks

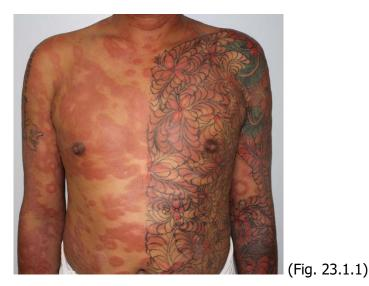

### Present illness:

1 year ago, he initially developed the skin lesions on trunk, face and all extremities, and had been treated with unknown intravenous medication. The eruption partially resolved with oral antihistamine.

2 weeks ago, the lesions became more erythema and edema, then he visit our clinic.

Past history: No underlying disease

## **Physical examination:**

A healthy man Vital signs: Normal HEENT: No facial palsy, no lagophthalmos, no lymphadenopathy Extremities: No joint deformity, no foot drop Neurological system: Pinprick sensation impairment at lesional skin, no peripheral nerve enlargement, no muscle atrophy

## Dermatological examination: (Fig. 23.1.1)

Generalized well-defined erythematous edematous plaques, some lesions arrange in annular pattern with decrease pinprick sensation, on the trunk, face, and extremities

### **Investigations:**

- Slit skin smear: Right ear 4+, left ear 4+, right arm 4+
- CBC, liver and renal functions were normal.

# Histopathology: (S16 - 32090, Abdomen) (Fig. 23.1.2)

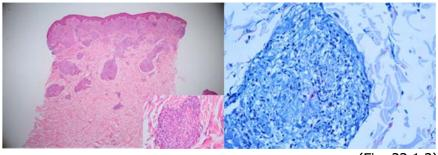

(Fig. 23.1.2)

Dense nodular infiltration of epithelioid and foamy histiocytes, intermingle with lymphocyte, plasma cells, forming tuberculoid

and sarcoidal granuloma along adnexal structure, including nerve bundle and arrector pili muscle

- Focally positive Fite staining

**Diagnosis**: Borderline lepromatous leprosy with type 1 reversal reaction

# Treatment:

- Multibacillary regimen: Rifampin 600 mg monthly, clofazimine 300 mg monthly and 50 mg daily, and dapsone 100 mg daily
- Oral prednisolone 60 mg daily (1 mg/kg/day)

Presenter: Kulsupa Nimmannitya, MD

Consultant: Ruedee Phasukthaworn, MD

### Case 23.2

A 51 year-old Thai female from Phayao

**Chief complaint**: Multiple erythematous nodules and plaques on the buttock, and extremities for 5 weeks

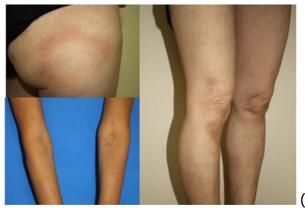

(Fig. 23.2.1)

**Present illness:** The erythematous rash initially appeared on the buttock and both legs without any symptoms for 5 weeks ago, then extended to the trunk. She has never been treated before and denies history of contact with leprosy patient.

### Past history: No underlying disease

#### **Physical examination:**

A healthy female Vital signs: Normal HEENT: No facial palsy, no lagophthalmos, no lymphadenopathy Extremities: No joint deformity, no foot drop Neurological system: Intact sensation, no peripheral nerve enlargement, no muscle atrophy

## Dermatological examination: (Fig. 23.2.1)

Multiple scattered ill-defined erythematous nodules on trunk and all extremities, with an annular erythematous plaque on the right buttock

Histopathology: (S17 - 26208, Right buttock) (Fig. 23.2.2)

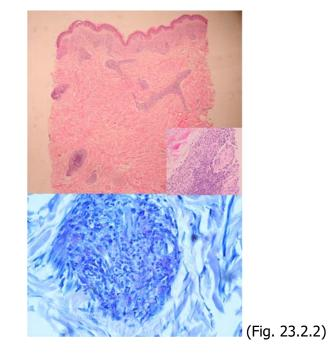

 Dense nodular infiltration of epithelioid and foamy histiocytes, intermingle with lymphocyte, plasma cells, forming tuberculoid and sarcoidal granuloma along adnexal structure, including nerve bundle and arrector pili muscle

- Strongly positive Fite staining

#### **Investigations:**

- Slit skin smear: Right ear 4+, left ear 2+, right elbow 5+, left arm -ve
- CBC: Normal

Diagnosis: Borderline lepromatous leprosy

#### Treatment

- Multibacillary regimen: Rifampin 600 mg monthly, clofazimine 300 mg monthly and 50 mg daily, and dapsone 100 mg daily

Presenter: Kulsupa Nimmannitya, MD

Consultant: Ruedee Phasukthaworn, MD

### **Discussion:**

Leprosy is a chronic granulomatous bacterial infection caused by *Mycobacterium leprae* with primarily affect the skin and peripheral nerves.<sup>1</sup> Based on the immunological response of the host to *M.leprae*, leprosy is classified into 5 major types: tuberculoid (TT), borderline tuberculoid (BT), mid-borderline (BB), borderline lepromatous (BL), and lepromatous (LL) forms.<sup>2</sup> A high cellular immune response is seen in cases with TT type, resulting in a low bacillary load and only a few skin lesions. Patients with the LL type have a high bacillary load and many diffuse skin lesions. The border line types are immunologically unstable and can be complicated by reversal reaction. Patients with borderline states have symptoms of both the TT and LL forms. Diagnosis is based on clinical signs, slitskin smear test, and skin biopsy. Currently, *M.leprae* can be detected by polymerase chain reaction and serologic assays for anti-PGL antibodies by means of the enzyme-linked immunosorbent assay (ELISA), which is useful in only multibacillary cases<sup>1</sup>

Leprosy reactions, including type 1 reversal reaction (T1R) and type 2 reaction (erythema nodosum leprosum), are induced by the host immune responses to *M.leprae*, and may occur before, during or after treatment.<sup>3</sup> T1R is a result of delayed hypersensitivity. It occurs in borderline patients and presents as erythema and edema of pre-existing skin lesions or the development of new lesions, and neuritis. Type 2 reaction is due to the formation of immune complexes in association with an excessive humoral reaction. It typically occurs when patients with lepromatous forms undergo treatment. It represents a small vessel vasculitis (cutaneous and systemic), of which the most common clinical manifestation is erythema nodosum leprosum (ENL). There are general symptoms, such as fever, malaise, myalgia, edema, arthralgia, and lymphadenitis. Internal involvement, such as liver or kidney damage, may also occur.<sup>2</sup> Neuritis may occur as part of ENL, but may be less dramatic than in T1R.<sup>4</sup>

Our patients were diagnosed as borderline lepromatous leprosy owing to the presence of compatible skin lesions which are multiple, asymmetry, infiltrative and punch-out lesions (with hypoesthesia occurred in the first patient), positive slit skin smear, and histopathological result. Additionally, the first patient had acute onset of erythema and edema of pre-existing skin lesions that made the suspicion of T1R, although the neuritis was absent at the time of diagnosis.

In terms of the treatment, the WHO recommends multidrug

therapy (MDT) with rifampicin, clofazimine, and dapsone for first-line treatment of leprosy.<sup>5</sup> Multibacillary (MB) cases, as our patients, are treated with rifampin 600 mg monthly, clofazimine 300 mg monthly and 50 mg daily, and dapsone 100 mg daily for 2 years.<sup>6</sup> In cases of T1R, MDT should be maintained and added by oral prednisolone (1-1.5 mg/kg/day). Treatment of T1R aims to control the acute inflammation and avoid possible nerve damage. The dose and treatment duration for the steroids should be adjusted according to clinical response. General improvement can occur within three months or take over six months.<sup>7</sup> Patients with recent neural lesions (less than 6 months in duration) respond better than those who undergo therapy at later stage.<sup>7</sup>

#### **References:**

- 1. Eichelmann K, González González SE, Salas-Alanis JC, Ocampo-Candiani J. Leprosy. An update: definition, pathogenesis, classification, diagnosis, and treatment. Actas Dermosifiliogr 2013;104:554-63.
- 2. Lastória JC, Abreu MA. Leprosy: review of the epidemiological, clinical, and etiopathogenic aspects part 1. An Bras Dermatol 2014;89:205-18.
- 3. Hattori M, Motegi S, Amano H, Ishii N, Ishikawa O. Borderline Lepromatous Leprosy: Cutaneous Manifestation and Type 1 Reversal Reaction. Acta Derm Venereol 2016;96:422-3.
- 4. Naafs B, van Hees CL. Leprosy type 1 reaction (formerly reversal reaction). Clin Dermatol 2016;34:37-50.
- 5. Lastória JC, Abreu MA. Leprosy: a review of laboratory and therapeutic aspects--part 2. An Bras Dermatol 2014;89:389-401.
- สถาบันราชประชาสมาสัย กรมควบคุมโรค. คู่มือการวินิจฉัยและรักษา โรคเรื้อน. กรุงเทพฯ:โรงพิมพ์สำนักงานพระพุทธศาสนาแห่งชาติ, 2553.
- 7. Nery JA, Bernardes Filho F, Quintanilha J, Machado AM, Oliveira SeS, Sales AM. Understanding the type 1 reactional state for early

diagnosis and treatment: a way to avoid disability in leprosy. An Bras Dermatol 2013;88:787-92.